# **SKELETAL SYSTEM**

DR. KUNTAL THAKUR Dept. of Physical Education, Khejuri College, Batatala, Purba Medinipur

### HUMAN SKELETAL

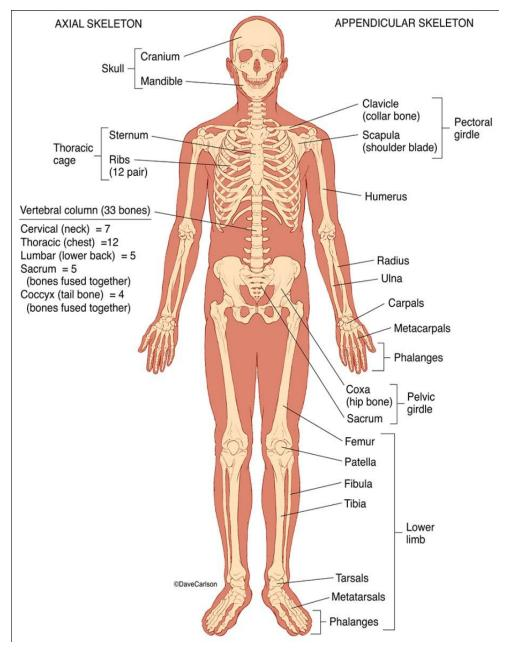

### UPPER & LOWER EXTREMITY

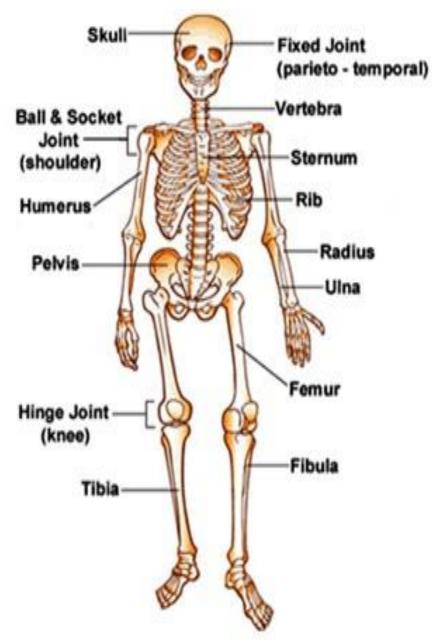

### WHOLE PART OF HUMAN SKELETAL

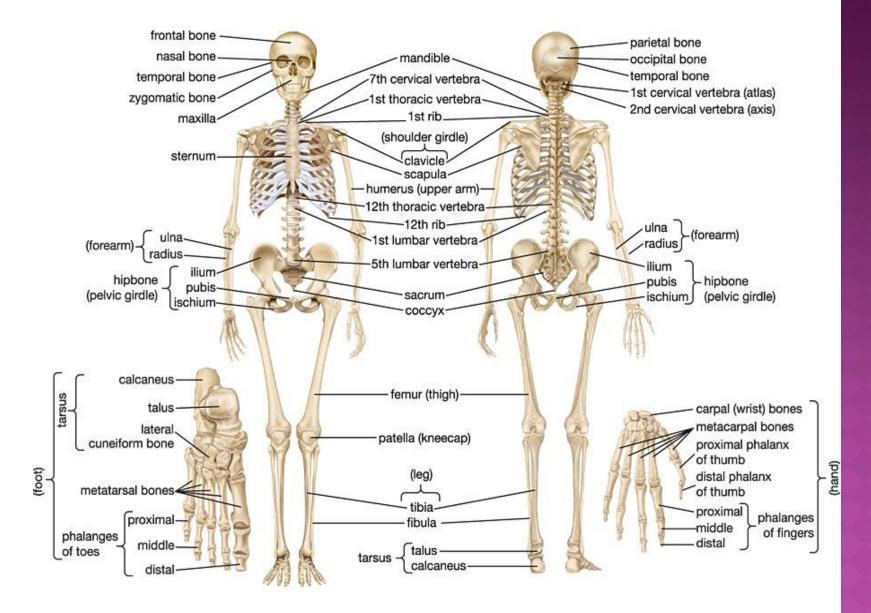

#### AXIAL & UPPER EXTREMITY

#### SKELETAL ANATOMY (ANTERIOR VIEW)

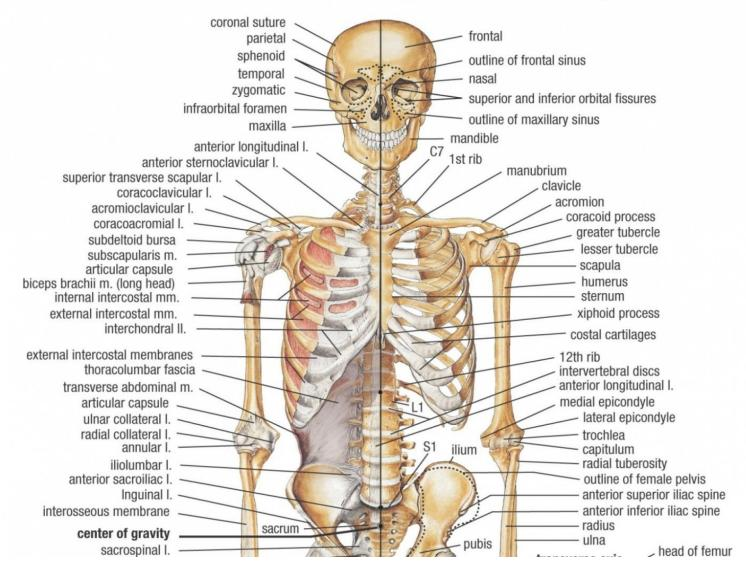

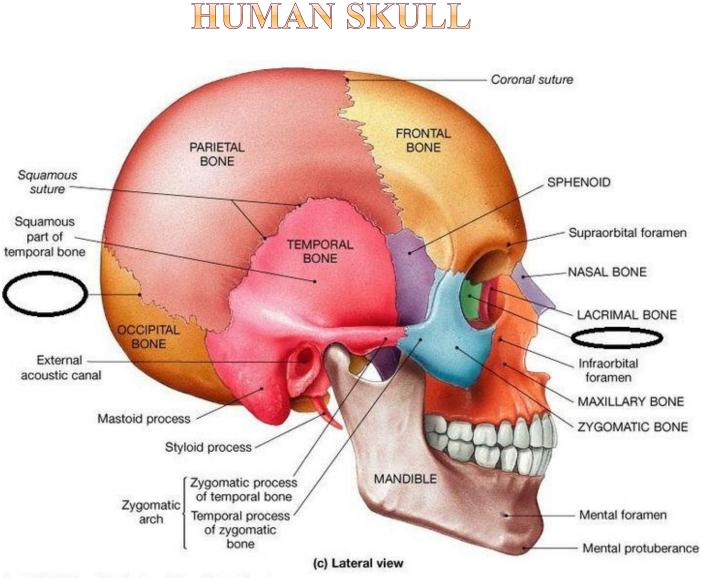

Copyright @ 2004 Pearson Education, Inc., publishing as Benjamin Cummings.

### THORASIC CAGE

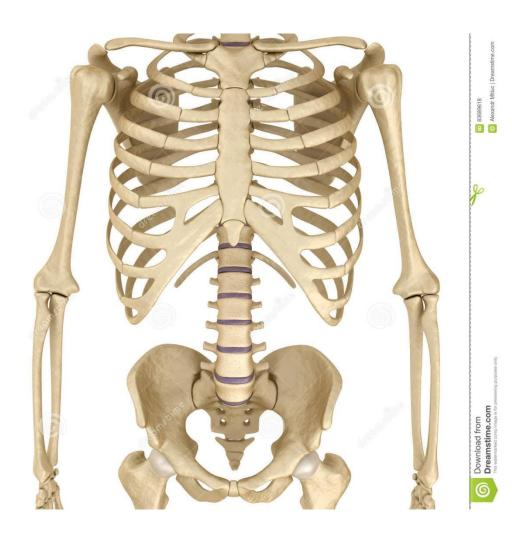

### TORSO WITH BACK BONE

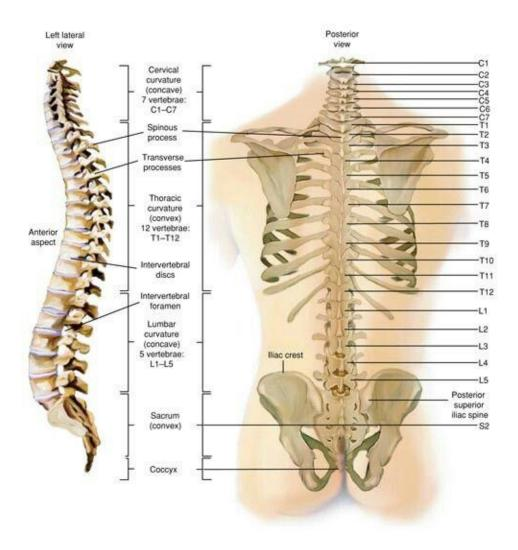

### HUMAN SPINAL CORD

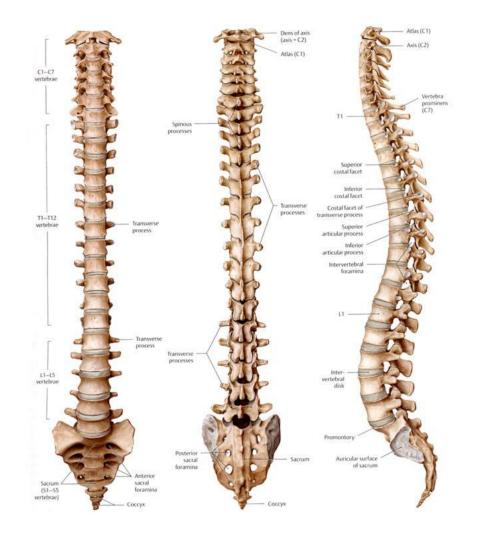

#### UPPER EXTREMITY

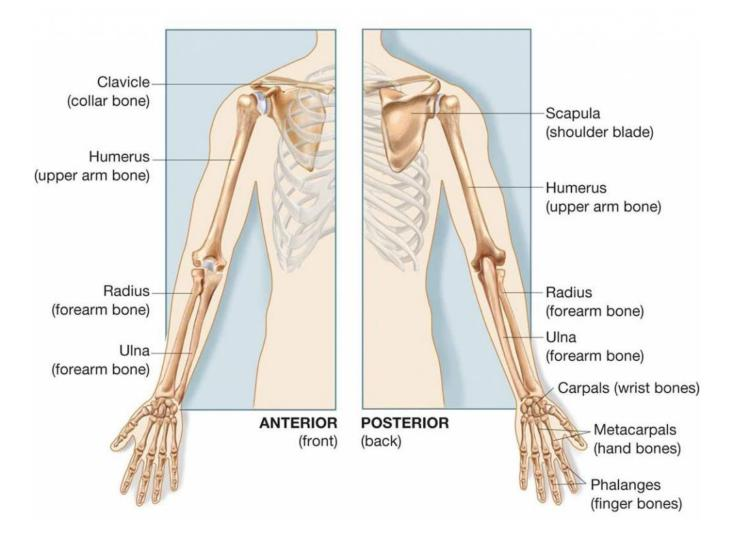

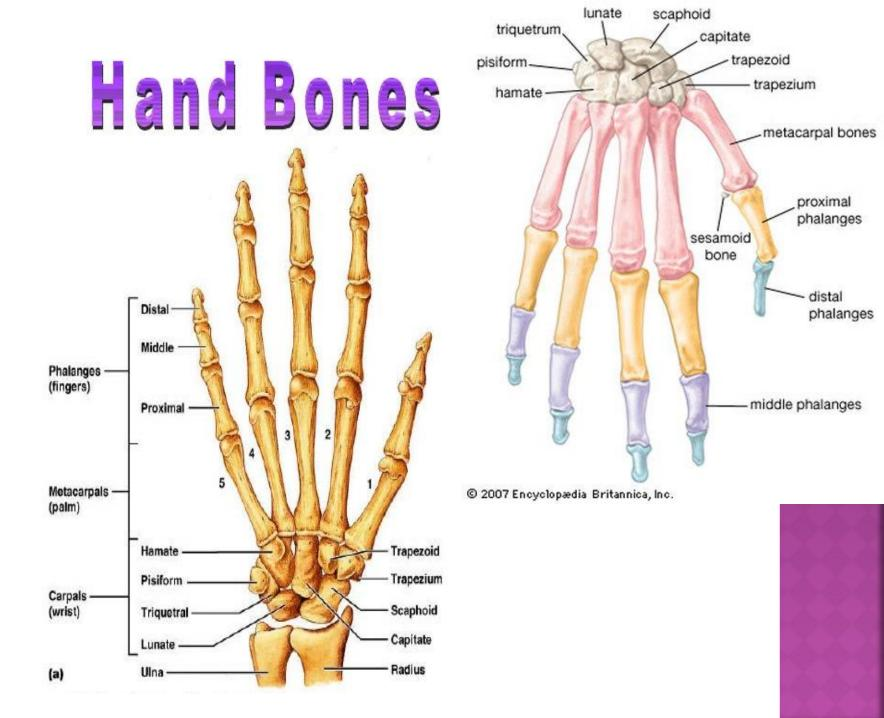

### LOWER EXTREMITY

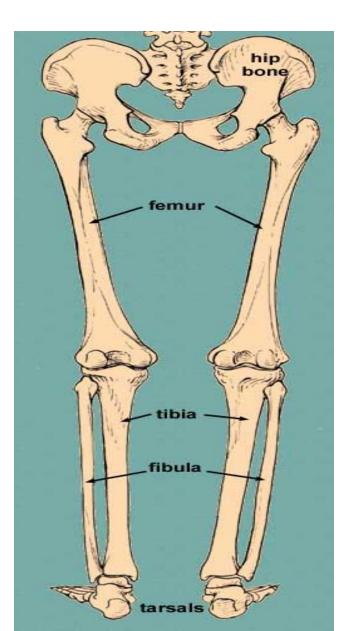

## PART OF LOWER EXTREMITY

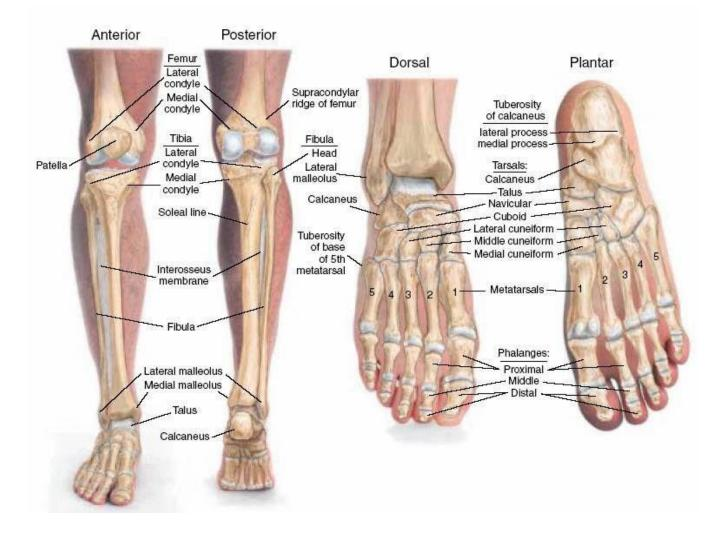

# ANKLE & FOOT

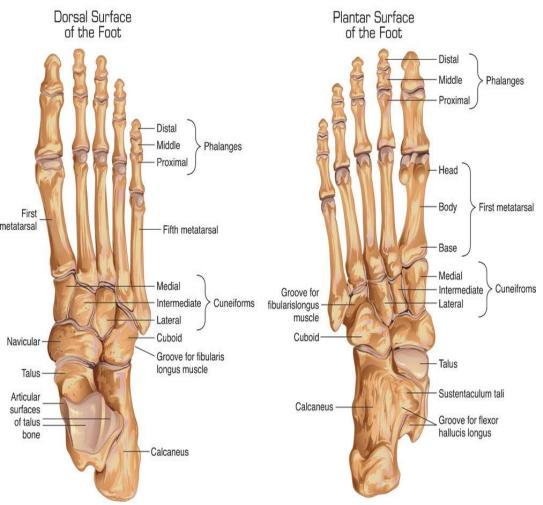

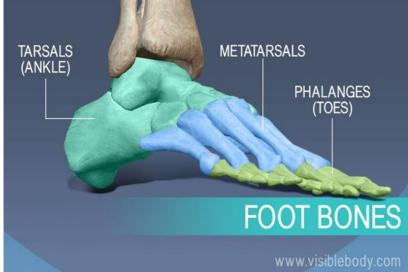

#### VectorStock®

VectorStock.com/4007766

#### SKELETAL POSITION DURING RUNNING

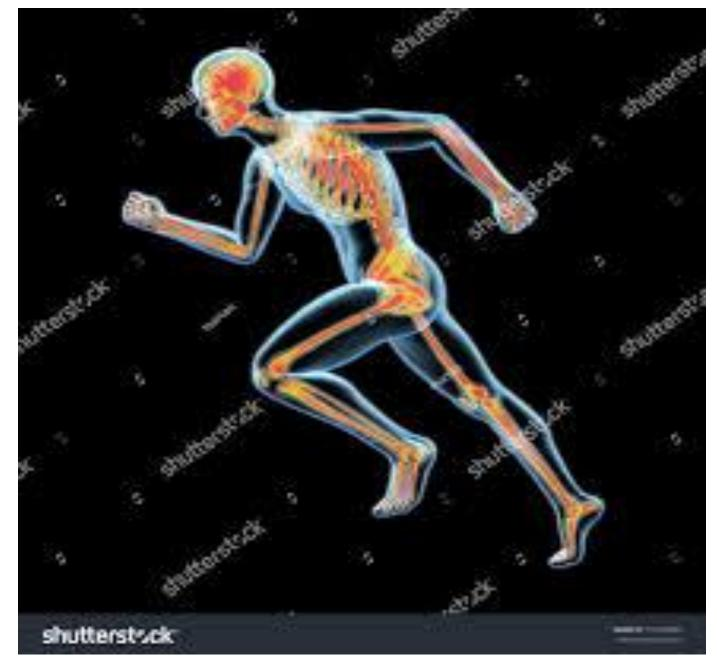

#### SKELETAL POSITION DURING HIGH JUMP

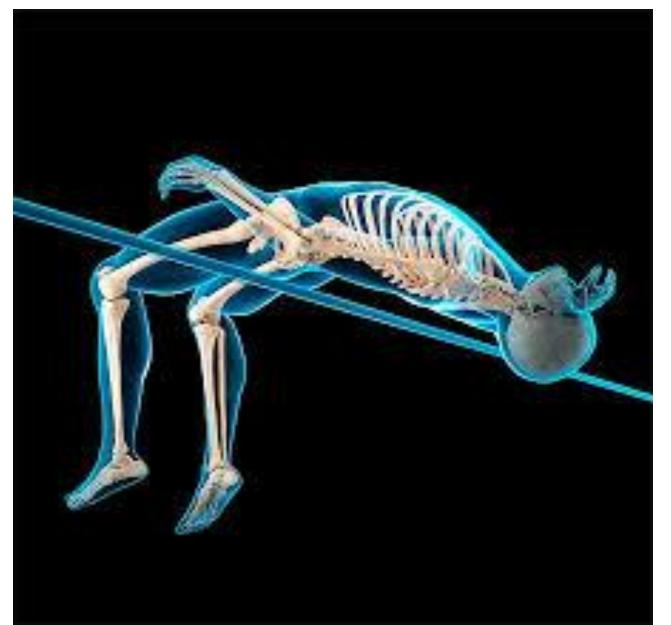

#### SKELETAL POSITION DURING BALANCING POSTURE

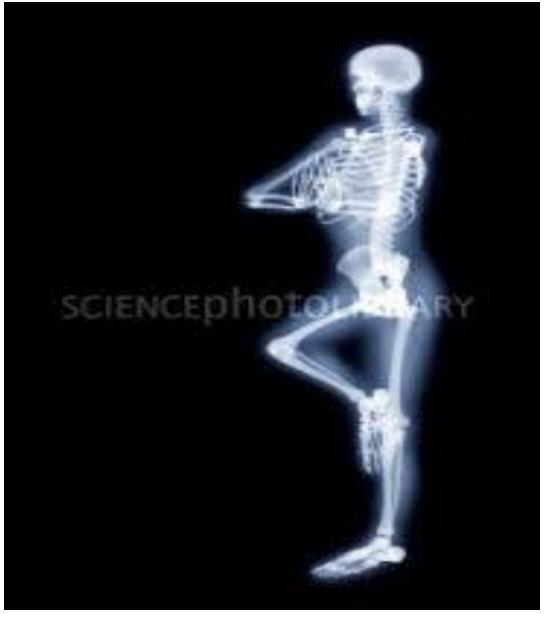

# THANK YOU